



PATIENT

Luna Saauchelli

PRESENTING CLINICAL SIGNS

History: Increased respiratory rate, arrhythmia intermittent, easily tired, Pt was on low dose of butorphanol 4:54pm; pt was trying to catch her breath 5:28 pm. Pt was trying to catch her breath 10:20 pm - pt was playing 11:30 am - Pt walked 1 mile.

SPECIES

Canine

HOLTER MONITOR FINDINGS AND RHYTHM ASSESSMENT

BREED

Maltese Mix

Time analyzed	18:51h
Mean heart rate	80bpm
Maximum heart rate	203bpm
Minimum heart rate	43bpm
VPCs	0
APCs	0

SEX

F

Interpretation: Underlying normal sinus rhythm with presumably appropriate rate variation (limited diary available). Max HR is with activity and appears sinus in origin. No arrhythmias observed.

AGE

1 year

Rhythm diagnosis: Normal sinus rhythm.

WEIGHT

4 lbs

RECOMMENDATIONS

Unremarkable recording. No arrhythmic cause for clinical signs is identified nor suspected in this signalment. Further systemic evaluation is advised.

INTERPRETED BY

Maggie Machen Lamy,
DVM, DACVIM
(Cardiology)

If an arrhythmia is persistently ausculted in the future, reassessment is recommended through a routine ECG recording.

IMAGING PERFORMED BY

IMAGES



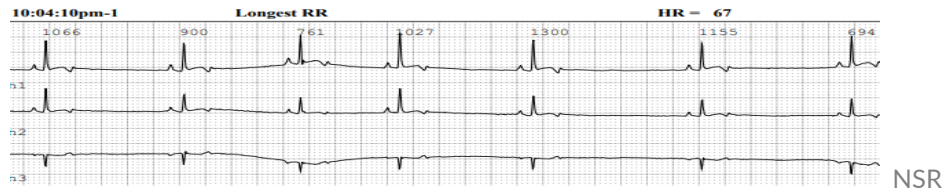

HOSPITAL NAME

Rockaway AH

The information and recommendations provided are based on the images presented by the referring veterinarian. No evaluation can be communicated regarding pathology that was not visible in the image/video clips provided.

REFERRING VET

Dr. Maniar

Thank you for this referral. If the clinical or image interpretation does not parallel your findings or if I can be of any further assistance please contact me.

Maggie Machen Lamy, DVM
Diplomate of the American College of Veterinary Internal Medicine (Cardiology)
info@sonopath.com

INVOICE

27802

DATE

12/3/22



PATIENT

Luna Saauchelli

SPECIES

Canine

BREED

Maltese Mix

SEX

F

AGE

1 year

WEIGHT

4 lbs

INTERPRETED BY

Maggie Machen Lamy,
DVM, DACVIM
(Cardiology)

**IMAGING
PERFORMED BY**

HOSPITAL NAME

Rockaway AH

REFERRING VET

Dr. Maniar

INVOICE

27802

DATE

12/3/22